Narrative Review Acta Medica Academica 2021;50(1):88-109 DOI: 10.5644/ama2006-124.328

Neoadjuvant Chemotherapy for Breast Cancer: Moving Beyond Pathological Complete Response in the Molecular Age

Elena Provenzano

Department of Histopathology, Addenbrookes Hospital, Cambridge, UK

Correspondence: elena.provenzano@addenbrookes.nhs.uk; Tel.: + 44 1223 256154; Fax.: + 44 1223 257003

Received: 14 January 2021; Accepted: 2 February 2021

Abstract

This review focuses on neoadjuvant chemotherapy for breast cancer which introduces practical issues for pathologists, including predicting response, optimising specimen handling, size measurement and assessment of residual disease, and recent advances in management of the axilla. The role of neoadjuvant chemotherapy in breast cancer is increasing, and it has become standard of care for high risk Human Epidermal Growth Factor Receptor 2 positive and triple negative breast cancers. The benefits of the neoadjuvant approach extend beyond pathological complete response to tumour downstaging permitting conservative surgical options in the breast and axilla, and assessment of response provides valuable prognostic information to enable escalation and de-escalation of adjuvant therapy to optimise oncological outcomes. Hence histopathologists play a vital role in patient management in the neoadjuvant setting. Optimal patient selection for neoadjuvant chemotherapy requires consideration of pretreatment histopathological and molecular tumour characteristics. Post chemotherapy, tumour staging can be challenging, and changes in criteria for measurement of primary tumour and metastases in the 7th and 8th editions of the TNM have led to confusion amongst pathologists. This review offers practical guidance on specimen handling and measurement of lesion size. Moving forwards more detailed information on degree of response will be required for adjuvant therapy decision making, and the Residual Cancer Burden is emerging as the preferred method for quantifying residual disease not just within clinical trials but in routine practice. Recent advances in management of the axilla are discussed, including the significance of minimal residual disease in the form of isolated tumour cells and micrometastases which portend a worse prognosis in the neoadjuvant setting. Conclusion. Neoadjuvant chemotherapy now forms part of routine breast cancer management, and detailed histopathological assessment and an understanding of the importance of molecular tumour biology is essential for clinical decision making.

Key Words: Breast Cancer • Neoadjuvant Therapy • Staging • Grading Response.

Introduction

Neoadjuvant chemotherapy (NACT) has evolved from treatment of locally advanced breast cancer to routine management of biologically aggressive disease, particularly oestrogen receptor negative (ER-) and/ or human epidermal growth factor 2 positive (HER2+) cancers. The neoadjuvant approach shows similar survival outcomes to adjuvant therapy, but offers potential advantages in both standard clinical care and clinical trial settings (1). Firstly, response to neoadjuvant therapy with complete eradication of disease or a reduction of tumour volume enables less aggressive surgical options, with the potential for breast conservation surgery (BCS) in patients that would have required mastectomy pre-treatment (2). There is also a growing body of evidence to support the role of sentinel node biopsy (SLNB) following NACT in both node negative and node positive patients, leading to avoidance of axillary clearance (ALND) following a complete response in the axilla (3-5). Interestingly, in our own multidisciplinary meetings, it is now the surgeons rather than the oncologists driving decisions regarding NACT. Tumour downstaging to enable conservative procedures can reduce surgical morbidity without compromising oncological outcomes, however NACT is not the correct approach for all cases and careful patient selection based on clinical features and histological and molecular tumour subtypes is essential to optimise results.

Perhaps even more importantly, assessment of response to NACT provides valuable prognostic information that is increasingly used to guide further adjuvant therapy (6). Complete pathological response (pCR) shows an association with survival outcomes across all molecular subtypes, although this is strongest for ER- and/or HER2+ disease (1, 7). As a result, pCR has been approved by the U.S. Food and Drug Administration (FDA) as a surrogate outcome to survival for neoadjuvant clinical trials in high risk breast cancer (8). The neoadjuvant context provides faster results in smaller cohorts of patients, and alongside novel adaptive trial designs such as ISPY provides exciting potential to screen new agents resulting in more rapid introduction of effective drugs into clinical practice (9, 10). Furthermore, patients who experience a pCR may not benefit from further adjuvant therapy, and there are trials looking at de-escalation of adjuvant therapy in complete responders (11). Hence accurate identification of pCR is vital for ongoing patient management, and requires careful and methodical histological assessment beginning with gross specimen handling.

At the other end of the spectrum, patients who show a limited response to NACT have a poor prognosis. Recent trials, including the KATHER-INE and CREATE-X trials, have shown improved survival outcomes with additional adjuvant therapy in incomplete responders with HER2+ and triple negative breast cancer (TNBC) respectively (12, 13). However, non-pCR encompasses a wide variation of response from almost complete response with minimal residual disease (MRD), to minimal or absent response with significant residual tumour. Some series have shown similar survival outcomes for patients with MRD to those who undergo a pCR, however the impact of residual disease volume on survival outcomes varies by molecular tumour subtype (14, 15). Assessment of the degree of response beyond pCR will form an integral part of patient care moving forwards.

Tumour staging post NACT also shows a strong association with survival outcomes (16, 17). Measuring residual tumour size can be challenging, particularly when there has been patchy response across the tumour bed. Definitions of size measurements used for staging in both the breast and axillary lymph nodes have evolved across the 6th, 7th and 8th editions of the TNM, leading to confusion amongst pathologists (18-20). Accurate staging is essential not only in determining patient prognosis, but to generate reliable population based data from cancer registries around the world.

Hence, the pathologist plays a key role in determining optimal patient care in the neoadjuvant setting. This review will focus on some of the key practical issues for pathologists, including predictors of response, optimising specimen handling, size measurement and assessment of residual disease, and recent advances in management of the axilla.

Predictors of Response to NACT

Response to NACT, including the likelihood of achieving pCR and its association with prognosis, is strongly linked to tumour biology (1, 21-25). This has important implications for clinical decisions regarding whether to give neoadjuvant versus adjuvant therapy, particularly if the goal is tumour downsizing to enable conservation. Breast cancer is generally divided into 3 broad molecular groups; luminal (ER+/HER2-), HER2+ and TNBC (25). HER2+ and TNBC show the greatest response to NACT, but even these tumour types contain subgroups with different behaviour.

NACT response of HER2+ breast cancers largely depends on ER status. ER+/HER2+ cancers given standard chemotherapy without HER2 targeted agents show a pCR rate of 18%, rising to 31% with the addition of trastuzumab (1). In contrast, ER-/ HER2+ tumours have a much higher pCR rate of 30% without trastuzumab and 50% with trastuzumab; the addition of pertuzumab gives pCR rates as high as 80% (26). The association between pCR and survival outcomes is also much stronger for ER-/HER2+ cancers (HR 0.29; 95% CI 0.17-0.50) without trastuzumab and HR 0.08(95% CI 0.030.22) with trastuzumab) than for ER+/HER2+ cancers where it does not reach significance (HR 0.57(95% CI 0.31-1.04) without trastuzumab and HR 0.56 (95% CI 0.23-1.37) with trastuzumab). ER+/HER2+ tumours also show a different pattern of recurrence with late relapses, in comparison to ER-/HER2+ disease where the majority of relapses occur within the first 5 years after diagnosis (27).

Similar differences are seen when clinically defined HER2+ tumours are classified as HER2-Enriched or luminal subtypes by gene expression profiling (28). Within the NOAH trial only 55% of tumours were HER2-Enriched, with 21% luminal, 7% basal and 18% normal-like. The pCR rate was significantly higher in HER2-Enriched compared with luminal HER2+ tumours (53% versus 29% respectively), and there was a larger improvement in event free survival with the addition of trastuzumab indicating greater benefit from HER2 pathway blockade (29). These findings have been confirmed in a meta-analysis of 16 neoadjuvant trials which showed a significant association with HER2-Enriched subtype and pCR in both ER+ and ER- disease (30). Recent reviews suggest intrinsic subtype as defined by PAM50 is a valuable adjunct to clinical receptor status in making decisions about NACT (27, 31). Studies have also suggested a relationship between higher HER2 protein expression, gene copy number >10 and HER2:CEP17 ratio >4.5 and improved pCR rates following NACT with trastuzumab (32-34). Cancers that are HER2 3+ on immunohistochemistry show higher pCR rates than those that are 2+ with HER2 gene amplification on FISH (35). Presence of intratumoural heterogeneity for HER2, more commonly found in association with equivocal cases and polysomy/ co-amplification of the HER2 and CEP17 probe sites, is also associated with lower pCR rates and poorer survival outcomes; in one series 10% of cases showed HER2 heterogeneity of which none went on to pCR (31). Newer drug conjugates which use the HER2 receptor to enter cells and have a bystander effect, such as trastuzumabderuxtecan, may prove to be an effective treatment option in these difficult cases. Approximately one third of apocrine carcinomas are HER2+; a recent study found androgen receptor (AR) positivity was associated with improved response to NACT with trastuzumab, and better survival outcomes in ER- disease (36). Other tumour features that have been associated with response to NACT in HER2+ disease include higher levels of tumour infiltrating lymphocytes (TILs), and presence of *PIK3CA* alterations has been associated with lower pCR rates and poorer survival (31).

TNBC form an even more heterogeneous group, perhaps unsurprising given they encompass several histological subtypes including salivary type and metaplastic carcinomas. Overall, TNBC show a pCR rate of 34% with a very strong association between pCR and survival outcomes (HR 0.16; 95% CI 0.11-0.25) (1). Modern chemotherapy regimens with inclusion of platinum agents have increased the pCR rate to over 50% (37). Gene expression analysis identified six different subtypes of TNBC which was revised to four subgroups; two basal-like, a mesenchymal, and a luminal AR group (38). The luminal AR group has high expression of genes related to AR signalling, and a response pattern similar to ER+ cancers with a relatively low pCR rate (29%) but better survival outcomes than other TNBC subtypes (39). The basal-like 1 group has a signature enriched for genes involved in proliferation and DNA damage repair and shows the highest pCR rate (49%) with intermediate survival outcomes, whilst the basal-like 2 group driven by growth factor receptor signalling has a low pCR rate (18%) and poor survival.

The original 6 types included an immune modulatory group with a pCR rate of 30% and a relatively good prognosis; this signature is now believed to reflect infiltration with TILs which is associated with chemotherapy response and improved outcomes in TNBC (38, 40). A recent meta-analysis confirmed the relationship between increasing levels of TILs with pCR, disease free survival (DFS) and overall survival (OS) in TNBC (41).

Metaplastic carcinoma is a subtype of TNBC associated with poor response to NACT and adverse survival outcomes. This reflects the difference in molecular profile compared to NST TNBC, with lower levels of genomic instability and a higher rate of EGFR and PI3K and Wnt signalling abnormalities (42, 43). In one single institution series of 18 patients, 7 showed no response or progressed whilst on treatment, and only 2 had a pCR (44). In another single institution series, there were 29 cases of metaplastic carcinoma that received NACT with a pCR rate of 17% (45). Interestingly, 4 of the 5 cases that had a pCR were matrix-producing metaplastic carcinomas with a pCR rate of 24% for this subtype, although pCR or tumour type were not associated with survival. There are several special types of TNBC associated with good prognosis, including adenoid cystic carcinoma, secretory carcinoma, the recently described tall cell carcinoma with reversed polarity (TCCRP), and low grade adenosquamous and fibromatosis-like variants of metaplastic carcinoma, where systemic therapy is not indicated (Figure 1). These tumours do not have the genomic instability typical of NST type TNBC, with adenoid cystic and secretory carcinomas characterised by translocations of MYB-NFIB and ETV6-NTRK3 genes respectively, and TCCRP with mutations in the IDH2 gene (46). The important thing is to recognise these cancers on core biopsy to prevent the patient from receiving unnecessary NACT. If the diagnosis is uncertain then primary surgery should be recommended.

Luminal, or ER+, breast cancers are generally associated with low pCR rates of 0-16% (1). In the intrinsic subtype classification, they are divided into luminal A with low proliferation and high expression of ER signalling genes, and luminal B cancers with high proliferation and/ or HER2 positivity (47, 48). Low grade ER+ tumours with low proliferation have a very low pCR rate (2-7%) but retain an excellent prognosis due to their response to endocrine therapy, and do not derive any additional benefit from chemotherapy (1, 48-52). Many invasive lobular cancers fall into the luminal A or low risk subtypes on gene expression profiling, and several studies have shown poor response to NACT with lower pCR rates than grade and ER matched ductal NST cancers, as well lower rates of tumour downstaging and BCS (53-57). In one study, lobular histological type predicted absence of response to NACT (58).

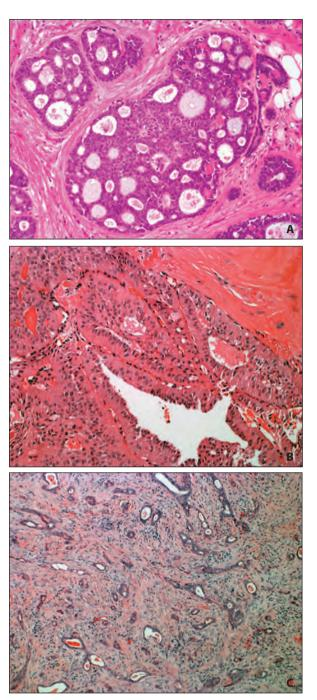

Figure 1. Special types of triple negative breast cancer associated with good prognosis: A) Classical adenoid cystic carcinoma (\times 20); B) Tall cell carcinoma with reversed polarity (\times 10); C) Low grade adenosquamous carcinoma (\times 20).

However, there is a subset of ER+/HER2- breast cancers with a worse prognosis in which chemotherapy is indicated; features associated with in-

creased responsiveness to NACT include grade 3, PR negativity and a high Ki67 labelling index (55). In the Cortazar analysis, grade 3 ER+ tumours had a pCR rate of 16%, with pCR showing a significant association with improved OS with a HR of 0.29 (95% CI 0.13-0.65) (1). High Ki67 has been shown to predict pCR in ER+/HER2- cancers, however there are difficulties interpreting the literature due to differences in methodology and variation in cut points (59-61). The most recent ASCO-CAP guidelines recognise a Low Positive ER group with nuclear staining in 1-10% of cells, representing less than 5% of ER+ cancers (62); many of these tumours have a basal-like gene expression profile (63, 64). In one trial, 18% of ER+/HER2- cancers were of basal intrinsic subtype, and these tumours had a pCR rate of 32% (65). This reinforces data from HER2+ cancers that intrinsic subtype provides additional information regarding benefit of NACT.

Specimen Handling

Surgical excisions post NACT are becoming increasingly common, and represent the most complex breast specimens handled by histopathology laboratories. Methodical detailed gross specimen handling is essential for accurate determination of pCR, assessment of response and tumour staging. For this to occur, communication between pathologists and the multidisciplinary team, with provision of adequate clinical information on pathology request forms is vital (66). At a minimum, the clinical notes need to state neoadjuvant therapy has been given and it's nature, with a clear description of the number of tumour foci and their location within the breast; a schematic diagram indicating the site of tumour/s is very helpful. Where available, details of tumour size on pre-treatment imaging should also be provided, as sampling should include the area of the original pre-treatment tumour bed, which may extend beyond macroscopically detectable residual disease.

Basic principles of specimen handling also apply in the neoadjuvant setting. Where national guidelines exist these should be followed. Good fixation is vital for subsequent histological interpretation, and specimens should be sliced when fresh if possible to ensure formalin penetration. When delays are likely, one option is to instruct surgeons on how to slice larger specimens such as mastectomies to aid fixation without compromising subsequent pathological evaluation.

Residual tumour is often more ill-defined and softer post NACT, especially if there has been a good response to treatment, making it more challenging to detect on gross assessment. Textural changes may be found on palpation, even if there is no visible tumour bed. Placement of fiducial marker clips at the time of diagnosis is extremely helpful in localising the tumour bed when there is no gross residual lesion, and is recommended even in patients planned for mastectomy to aid localisation of the tumour bed (67). Gel foam or larger metallic clips may be seen on slicing; gel foam clips appear as a cyst filled with gelatinous substance (68). Alternatively, the markers can be identified on x-ray of the specimen slices. Where the tumour was associated with malignant calcification this can also be identified on specimen x-ray, although calcifications can increase or decrease with NACT, and the presence of residual calcification does not show a good correlation with pathological tumour response (69).

As residual tumour is harder to delineate macroscopically, it is typically necessary to take more sections than in the adjuvant setting. Blocks should include any gross residual disease and/ or marker clips, and adjacent uninvolved tissue to encompass the extent of the tumour on pre-treatment imaging (67, 70). For small wide local excision (WLE) specimens it is prudent to submit the entire specimen for histological evaluation. For larger WLE or mastectomy specimens, close clinical-pathological correlation guided by the imaging findings to localise the site of the tumour bed is preferable to exhaustive blind sampling. There is some guidance on the number of blocks required for diagnosis of pCR and assessment of response. The US FDA have recommended taking one block for every cm of tumour size on pre-treatment imaging, or at least 10 tumour blocks, whichever is greater (8). In guidance published in 2015, the international Residual Disease Working Group advised taking blocks representing the full face of the pre-treatment tumour area from every 1-2 cm slice of the specimen, up to a maximum of 25 blocks (70). To determine the Residual Cancer Burden (RCB), described below, five sections representing the maximum cross section of the tumour bed is sufficient to estimate residual tumour cellularity (71). If clip site or tumour bed changes are not present in the initial sections, it may be necessary to review the specimen and take further blocks. Additional routine blocks, such as those for assessment of margins, should also be taken as per the adjuvant setting.

Precise description of where blocks have been taken is essential for reconstruction of the specimen from the glass slides to enable size and cellularity estimates. A visual annotation of the position of blocks on sketched diagrams, photographs of specimen slices, or copies of specimen radiographs is the best way to do this, and is invaluable in subsequent reporting of the microscopic findings. Where available, large tissue cassettes or 'megablocks' are helpful for measurement of lesion size and assessment of margins.

Defining pCR

The ultimate goal of NACT is the attainment of pCR, i.e. the complete eradication of invasive disease. The broadest definition of pCR is the absence of residual invasive disease in the breast and axilla (ypT0 ypN0 and ypTis ypN0 - the y prefix indicating post NACT). The overall rate of pCR decreases according to the stringency of definition used; in a pooled analysis the rate of pCR was 22% for no invasive tumour in breast only, 18% for no invasive tumour in breast and axilla, and only 13% for no invasive tumour or DCIS in the breast and no disease in the axilla (1). Early clinical trials considered pCR in the breast only, however up to 4% of patients who have a pCR in the breast will have residual disease in the axilla (72). Residual disease in the axilla, including the presence of isolated tumour cells (ITCs) and micrometastases, is associated with worse survival outcomes independent of tumour response in the breast. Several series have shown number of involved nodes and size of largest metastasis post NACT to be the strongest determinants of overall survival (72-74). Hence, currently accepted definitions of pCR require absence of residual disease in the axilla also. Importantly, whilst ITCs are staged as ypN0(i+), their presence indicates treatment resistant residual disease and is not regarded as pCR (19).

Whether the presence of residual DCIS should be considered pCR is controversial. A pooled analysis found no difference in survival outcome with residual DCIS alone (1), however in a cumulative analysis of their trials the German Breast Group found residual DCIS was associated with worse DFS but not OS (7). This may be due to increased local recurrence risk with incompletely excised DCIS, although a differential response in DCIS and invasive components has been reported in HER2+ disease (75). The histopathology report should include a comment on the presence of residual DCIS in the breast regardless of the definition of pCR used, along with measurement of its extent and proximity to margins as per the minimum dataset in the adjuvant setting.

A rare but challenging scenario with respect to staging is the presence of lymphovascular invasion (LVI) in the absence of a residual invasive tumour focus. Firstly, ensure that the tumour bed has been adequately sampled and invasive tumour has not been missed. An alternative possibility is invasive disease or DCIS with retraction artefact; immunostaining for a lymphatic marker such as D2-40 (podoplanin) may be helpful in distinguishing the two (Figure 2) (70). When presence of residual LVI alone is confirmed, although this is strictly staged as ypN0, it should not be regarded as pCR, similar to the scenario with ITCs above. If the area of LVI is localised, the LVI itself can be measured and cellularity assessed to quantify residual disease and calculate the RCB. This pattern of residual disease has been associated with poor survival outcomes in small series (76, 77), although one slightly larger study suggested that pre and post treatment nodal involvement are also important (78).

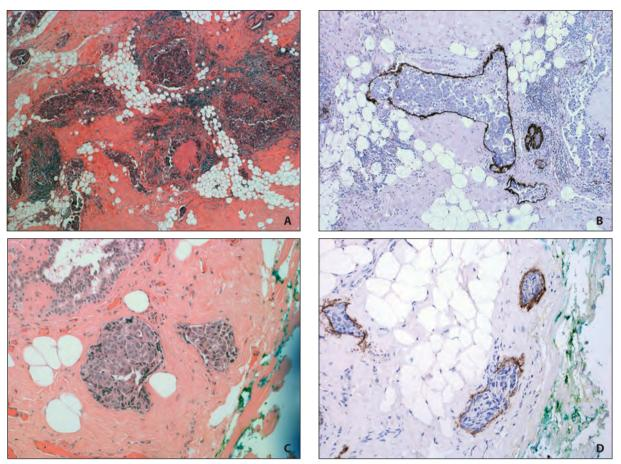

Figure 2. Residual invasive carcinoma predominantly in the form of LVI (A); D2-40 immunohistochemical staining distinguishing tumour in lymphatic spaces from invasive disease (B); Tumour adjacent to a margin confirmed as LVI on D2-40 staining (C+D).

TNM Staging

Traditional staging systems, such as the TNM and Nottingham Prognostic Index (NPI), retain prognostic significance following NACT (16, 79). Pathological TNM staging post NACT is given a y prefix. There have been modifications to how primary invasive tumour and metastases are measured for staging purposes in the 7th and 8th editions (18, 19), which are summarised in Table 1. Although only currently applied following primary surgery, there is emerging evidence that the AJCC prognostic stage incorporating grade and receptor status introduced in the 8th edition is also predictive of outcome post NACT and may provide better discrimination of prognostic groups (17, 80). Future staging systems incorporating both molecular tumour characteristics and tumour response are required.

There are two main patterns of response seen on serial imaging in patients receiving NACT (81, 82). The first is concentric shrinking, where there is a single tumour mass that progressively decreases in size. Measurement of tumour size in this situation is relatively straight forward as there is a single invasive tumour focus. Tumour bed changes may extend beyond the invasive carcinoma, however it is the maximum residual invasive cancer size that is measured; surrounding stroma without invasive tumour is excluded (Figure 3) (66, 70, 71).

The second pattern is the scatter or Swiss cheese pattern, where there is a patchy response with scattered foci of residual enhancement across the tumour bed. This pattern is a reflection of inTable 1. Definitions Used for Primary Tumour and Metastasis Measurement in Residual Cancer Burden and Subsequent Editions of the TNM Staging System

Staging system	Size measurement breast	Size measurement nodal metastases
Residual Cancer Burden	Maximum size residual invasive disease in two dimensions. Scattered foci measured as a single lesion including areas of intervening fibrosis.	Maximum dimension metastatic focus including associated fibrosis. ITCs regarded as positive.
AJCC/ UICC 6 th edition	Maximum size residual invasive disease in one dimension. Scattered foci measured as a single lesion including areas of intervening fibrosis.	Maximum dimension metastatic focus including associated fibrosis. ITCs regarded as negative.
AJCC/ UICC 7 th edition	Measurement largest contiguous tumour focus, with use of (m) classifier if multiple deposits present across the tumour bed	Maximum dimension size of metastatic focus including associated fibrosis. ITCs regarded as negative.
AJCC/ UICC 8 th edition	Measurement largest contiguous tumour focus, with use of (m) classifier if multiple deposits present across the tumour bed	Maximum dimension of largest contiguous tumour cell deposit excluding associated fibrosis. ITCs regarded as negative.

ITCs=Isolated tumour cells.

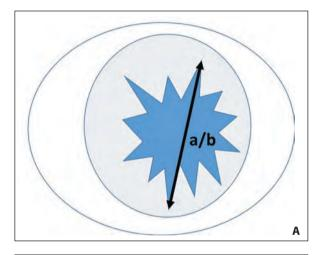

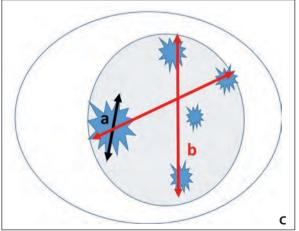

tratumoural heterogeneity leading to a differential di response to NACT. At the histological level, this is seen as separate nests and islands of tumour cells

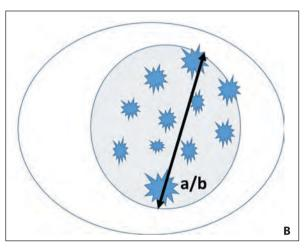

Figure 3. Schematic diagrams illustrating measurement of tumour size post neoadjuvant chemotherapy. Hatched area is stromal reaction: a) is maximum size measurement according to 7th/8th edition TNM; b) is maximum size measurement used for RCB. A) Concentric shrinking pattern. Size of residual invasive tumour is measured excluding tumour bed extending beyond the invasive focus: a and b are the same. B) Scatter pattern with even distribution of tumour islands across tumour bed, measured as a single focus: a and b are the same. C) Scatter pattern with unevenly scattered tumour foci: a is the largest individual focus (black line); b is the size of the entire lesion including all foci and intervening fibrosis (red line).

dispersed within an ill-defined background of reactive fibrous stroma (Figure 4).

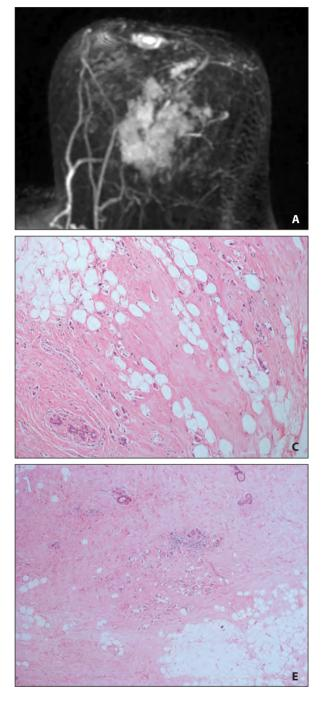

Perhaps unsurprisingly, the pattern of response has been shown to correlate with molecular subtype. In one series looking at histological findings, TNBC was more likely to show the concentric shrinking pattern, whilst ER+/HER2- and HER2+ tumours more commonly showed the scatter pat-

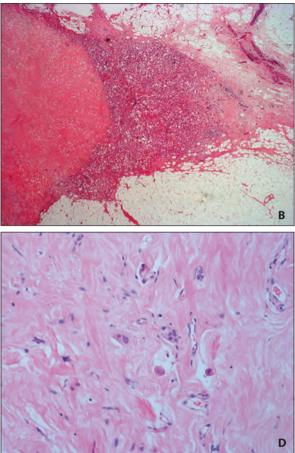

Figure 4. Example of tumour showing scatter pattern of response. Pre treatment MRI showed a single tumour (A). Post treatment histology showed widely dispersed residual tumour foci with intervening fibrosis (B-E). For TNM staging the largest single focus is measured, however to calculate the RCB the entire size including intervening fibrosis is measured in 2 dimensions.

tern of response (53%, versus 11% and 29% respectively) (83). On closer analysis, the HER2+ tumours differed by ER status, with 78% of ER+/ HER2+ tumours showing the scatter pattern compared with 53% of ER-/HER2+ cancers. Of interest, presence of macrophages in the tumour bed was also associated with TNBC, whereas elastosis and myxoid change was more common in ER+/HER2cancers. In contrast, the study of Ballesio et al looked solely at MRI patterns of response and found that ER-/HER2+ showed a concentric pattern, whilst TNBC showed a multinodular pattern (82).

The scatter pattern has been associated with a higher locoregional recurrence (LRR) rate post

breast conservation surgery and increased risk of positive margins. Standard definitions of clear margins as 'tumour at ink' are likely to be inadequate in this context, and if residual invasive tumour lies in close proximity to the margin with transection of the tumour bed consideration should be given to re excision (2). The MD Anderson group identified four features associated with increased risk of LRR post NACT; clinical nodal stage 2/3, residual invasive tumour size >2 cm, scatter/ multifocal pattern of residual disease and presence of LVI (84). A recent study found no difference in LRR rates between a margin <1 mm and wider margins of excision, although numbers were too small for meaningful subset analyses (85). When assessing margin status in BCS specimens post NACT, it is important to comment on the presence of tumour bed at the inked margin, however this is not an indication for further surgery in the absence of invasive tumour or DCIS. When the clip site/ tumour bed is located centrally within the specimen and has been well sampled, then excision is most likely adequate even if tumour bed extends to margins. However, if the clip site/ tumour bed lies at the edge of the specimen this should be noted in the histopathology report, and multidisciplinary discussion is needed to determine if the tumour bed has been accurately targeted and adequately sampled.

Accurate determination of lesion size can be particularly challenging with the scatter pattern, and this is further complicated as the TNM and various national and international guidelines differ in their approach to what is measured (70, 86). The original approach was applied in TNM 6th edition (20). Where there is a single lesion present on pre-treatment imaging and the tumour cells are present within a reactive stromal tumour bed, then the residual disease is treated as a single tumour with the maximum extent being the area involved by all the residual islands of tumour cells including intervening stroma; i.e. residual islands of tumour cells, although separated, are treated as a single lesion and measured together (Figure 3, Table 1). As above, tumour bed beyond the residual invasive foci is not included. This is the tumour size measurement used to calculate the RCB, and adopted by the U.K. Royal College of Pathologists (87, 88), and has been shown to correlate with survival (16).

The method of size measurement was amended in 7th edition TNM, whereby if the residual tumour consists of multiple nests in a fibrotic stroma, the largest contiguous focus of invasive carcinoma is measured and used for ypT staging, with the 'm' modifier to indicate multiple tumour foci are present (18, 19). So in simple terms, the largest single tumour focus is measured and this is used for TNM staging; other foci and the associated stromal background are NOT included. Confusion arises in what precisely is meant by a 'contiguous focus', and an element of practical judgement is required. My approach is to look at the way the residual disease is distributed across the tumour bed; if there are discrete foci situated some distance from each other, I regard them as separate foci and measure them individually. If the tumour foci are distributed relatively evenly across the tumour bed, then I measure it as a single large focus (Figure 3). For this situation, a more detailed descriptive report including both measurements is often best; for example 'Residual invasive carcinoma is present as scattered islands of cells extending across a tumour bed 52 mm by 36 mm, the largest single focus measuring 16 mm in maximum dimension'. This scenario would have a T classification of ypT1b(m). When there were multiple tumours present on pre-treatment imaging, the residual tumour foci are separated by intervening normal breast tissue, or are morphologically distinct with different grade and/ or histological subtype, then they should be regarded as distinct tumour foci and measured independently. Response should be assessed separately for each focus.

Evaluation of nodal metastases can also be more complex post NACT. The number of positive nodes, the size of the largest metastatic deposit measured microscopically and the presence of extracapsular extension should be reported. The presence of fibrosis or evidence of regressed metastatic disease should be documented; metastasis with complete regression has an intermediate prognosis to a true negative axilla, and an estimate of the number of positive nodes pre-treatment will influence decisions to give adjuvant regional radiotherapy (70). If a node was clipped pre-treatment, then presence of the clip site should be documented and specific comment made as to presence of residual disease and treatment effect in the clipped node. As with the primary tumour, there is a lack of agreement in how to measure disease in this setting that generates confusion amongst pathologists. In the 6th and 7th edition TNM the approach was to measure the size of the entire area involved by metastatic tumour including intervening fibrosis (18, 20); as in the breast, this is the distance between tumour cells, and fibrous tissue extending beyond metastatic tumour cells is excluded. This is also the maximum metastasis size measurement used for calculating the RCB, and has been

associated with survival (71, 72, 74). The 8th edition TNM has changed the method of measuring metastases to the size of the largest contiguous focus in the node not including tumour associated fibrosis (19). According to the definition in adjuvant disease, a contiguous focus is tumour cells directly in contact with one another without intervening lymphocytes. When there has been good response to NACT, residual metastatic disease is often present as scattered single cells within a reactive fibrous background and this is now defined as ITCs under the 8th edition (Figure 5). This could potentially downstage nodal involvement in a significant number of patients, and again an element of clinical judgement is required. My personal approach, as with the primary tumour, is to look at

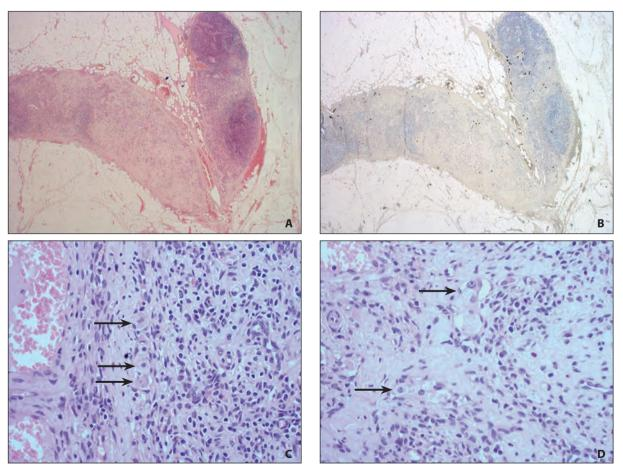

Figure 5. Lymph node post chemotherapy showing an area of fibrosis containing scattered single cells and small clusters, classified as isolated tumour cells in the 8th edition TNM: A) Low power H&E showing area of fibrosis; B) Low power cytokeratin stain highlighting distribution of residual tumour cells; C-D) Higher power images of residual tumour cells (bold arrows) on H&E (×40 magnification).

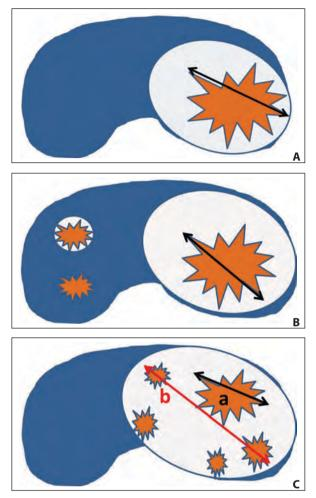

Figure 6. Schematic diagram illustrating measurement of metastases post neoadjuvant chemotherapy. Hatched area represents associated fibrosis. A) Single metastatic focus within area of fibrosis. Measure extent of tumour only, not background fibrosis extending beyond tumour. B) If multiple separate foci of tumour, with or without fibrosis, them measure the largest single focus. C) Scattered metastatic foci in a single area of fibrosis: a) size of largest single contiguous cluster of cells excluding background fibrosis used for TNM staging (black line); b) maximum size including all foci and intervening fibrosis (red line) used to calculate the RCB.

the pattern of spread of the tumour cells across the metastatic deposit; if they form discrete foci a distance apart then these should be measured individually, however if they are evenly dispersed cells/ foci across the area of fibrosis I measure the entire lesion as a single deposit (Figure 6).

The interpretation of ITCs is a particular source of controversy in the neoadjuvant setting (70).

ITCs are handled the same way as in the adjuvant setting in the TNM Staging System and are classed as node negative [ypN0(i+)] (19), whereas in the UK reporting guidelines nodes containing ITCs should be counted as positive (87). Regardless of whether they are considered positive or negative, ITCs post NACT represent tumour cells that have persisted despite systemic therapy and have different significance to the adjuvant setting and it is agreed they should not be regarded as axillary pCR. There is considerable evidence that the presence of any residual tumour cells in the axillary lymph nodes following NACT, even in the form of ITCs, is associated with worse prognosis (72-74). In a recent series examining a US National Cancer Database (NCD) cohort, ITCs were associated with poorer survival outcomes with 83% 5 year OS compared with 89% for ypN0; this was present in patients that were cN0 and cN1 pre-treatment (66% and 81% increase in mortality respectively), with the greatest impact on TNBC (89).

Assessing Response

Whilst early clinical trials showed a drop in proportion of cases classified as pCR following central histology review compared with local reports (90), our own experience with the ARTEMIS trial showed excellent agreement between source laboratory reports and central review with respect to pCR (91). However, in an audit of local pathology reports as part of the trial, only 45% of reports included an assessment of tumour response in the breast, dropping to 30% for response in the axillary lymph nodes (92). A similar review of external pathology reports is being undertaken as part of the UK multicentre PARTNER trial, and whilst most reports now include a general comment on presence or absence of response in both the primary tumour and axillary nodes, the majority still do not incorporate formal grading of response (unpublished data).

There are two main approaches to assessment of residual disease post NACT. The first examines actual response by comparing tumour cellularity before and after treatment. Response to NACT is

often accompanied by a reduction in tumour cellularity, and this is associated with improved survival outcomes. Comparison between pre and post treatment cellularity forms the basis for several grading systems of response, including the Chevallier, Sataloff, Miller-Payne and Pinder systems (93-96). The second approach is quantification of residual disease post NACT by looking at invasive tumour size and cellularity, the main example of which is the RCB proposed by Symmans et al. (71). Newer systems such as the Neo-Bioscore have been developed that incorporate tumour molecular profile and biomarkers such as Ki67, although these are currently not in widespread use (60, 97, 98). The different systems have advantages and disadvantages and at present there is no one universally agreed system; readers are referred to review articles comparing the different systems (99-101). The important thing for pathologists is to work closely with their oncology colleagues to agree which system to use.

Residual Cancer Burden

The RCB is presently the most widely used system and will be described in more detail; it has been well validated, is simple and reproducible (91, 102, 103), and shows a strong association with survival outcomes across all molecular subtypes. As a result the RCB has been incorporated in the soon to be released International Collaboration on Cancer Reporting (ICCR) minimum dataset for breast pathology reporting post NACT. The RCB website provides detailed instructions on how to assess the RCB score, including macroscopic specimen handling, a visual guide to estimating the percentage of residual tumour cells, and an online calculator that provides both the numerical RCB score and RCB class (88).

The RCB incorporates four variables; maximum invasive tumour size measured in two dimensions, average residual invasive tumour cellularity, number of positive lymph nodes and size of largest metastasis. There are several important things to note when making measurements for the RCB. The website refers to primary tumour bed area; 'tumour bed area' refers to the size of the residual invasive cancer, i.e. the greatest distance between invasive tumour cell foci (Figure 3). Background stromal changes such as reactive fibrosis or DCIS that extends outside the limit of the invasive tumour are not included. It is not necessary to measure the area of stromal change, just the dimensions of the residual invasive disease. Second, the invasive tumour dimension for the RCB includes intervening background stroma, i.e. include fibrosis between invasive tumour cell foci. If there are scattered islands of tumour cells across the tumour bed you measure the total size across all the islands as a single lesion, unless there are multiple separate primary tumours. This is different to the size measurement for TNM staging from the 7th edition onwards, described above (Table 1, Figure 3). Similarly, when evaluating cellularity, the entire tumour area including intervening fields with no tumour should be assessed to calculate the average, not just fields that contain tumour cells.

There are similar caveats in evaluating the nodal disease. The total nodal count includes all nodes that contain tumour cells including nodes with ITCs only, although these are not regarded as positive nodes for TNM staging. As with invasive tumour, the size of the largest metastasis is the greatest distance between tumour cells within a lymph node including background reactive fibrosis between metastatic tumour cell islands, but not fibrosis that extends outside the metastasis. Again, this is different to how metastases are measured according to the 8th edition of the TNM (Table 1, Figure 6)

These values are combined in an algorithm available online that calculates a continuous numerical score, and places residual tumour in 3 classes with class I representing MRD and class III extensive residual disease. Although class I correlates with excellent response and class III with poor response, this system is not strictly a measure of response as cellularity in this case is absolute cellularity post treatment rather than the change in cellularity. Indeed low cellularity post-treatment does not necessarily equate with response as some cancers, e.g. lobular cancers, are hypocellular to begin with. Cellularity is heavily weighted in the algorithm, so small tumours with a high cellularity will often end up as RCB II, whereas larger tumours with low cellularity can still be RCB I.

As mentioned, both RCB class and the RCB score as a continuous variable show an association with survival outcomes across all molecular subtypes, although the nature of the relationship varies by subtypes (14). Early data suggested for TNBC, patients that achieve RCB I have an excellent prognosis similar to that of pCR. A more recent multicentre pooled analysis with larger numbers has shown a linear relationship between RCB and BCSS, with a small but significant difference between pCR and RCB I (15). In contrast, for ER-/ HER2+ patients the curve has a slightly different shape with a steeper rise at low levels of residual disease that plateaus out across higher RCB scores suggesting even small volumes of residual disease has an adverse prognosis for this subtype. ER+/ HER2- cancers had the opposite profile with the curve rising slowly across low volumes of residual disease and a steeper rise beginning in RCB II. The relationship between residual disease and survival in ER+/HER2- cancers has been a source of controversy, with these tumours having a relatively favourable prognosis despite low pCR rates and a poorer correlation between residual disease and survival outcomes; this data confirms the prognostic relevance of RCB for this subtype, and molecular type-specific RCB class cut-offs could improve clinical accuracy. This highlights the importance in considering molecular subtype when assessing residual disease, and the future need for a combined system including anatomical residual disease extent and tumour biological characteristics.

Whilst ypAJCC and RCB staging both provide a quantitative assessment of residual disease and show an association with survival outcomes, an analysis of cases from the I-SPY-1 trial showed a discrepancy in classification in up to one third of cases using 7th edition TNM (104). Of 55 discrepant cases, 36 had a higher RCB class, and 19 had a higher ypAJCC stage. The source of discrepancy was weighting of lymph node involvement and tumour cellularity in the RCB. For example, a small tumour with high cellularity will be low AJCC stage but RCB class II, and conversely a large tumour with low cellularity will have a higher stage but a relatively low RCB score. For discrepant cases, if residual disease was RCB or ypAJCC stage 3 there was a poor outcome suggesting the two systems are complementary.

Management of the Axilla

In patients that are axillary node negative pretreatment, the safety and accuracy of SLNB post NACT has now been established in several large series with identification (IR) and false negative rates (FNR) comparable to the adjuvant setting. A meta-analysis found IR of 93-97%, a FNR of 6% and axillary recurrence rates of 2% (105). In patients with proven positive axillary lymph nodes pre-NACT surgical management of the axilla is still subject to debate. Early series showed huge variation in results, with one meta-analysis finding an IR of 68-100% with a pooled FNR of 11%, although the FNR was as high as 33% in individual studies (106). However, the reliability of SLNB in node positive patients has now been examined in several prospective clinical trials, and with better patient selection and the evolution of targeted axillary sampling techniques is yielding more promising results.

Early evidence came from the NSABP-B27 trial, where a subset of 428 patients underwent SLNB followed by ALND; the SLN was positive in 36%, and in 56% was the only positive node (107). The FNR was 12% for patients that were cN1-2, and in patients with breast pCR this fell to 2%. Subsequently, the ACOSOG Z1071 trial specifically addressed the question of post NACT SLNB in patients with biopsy proven axillary metastases with no prior axillary surgery (108). Patients underwent SLNB followed by completion ALND; the overall nodal pCR rate was 41%, rising to 49% in TNBC and 65% for HER2+ disease, and in 21% residual nodal disease was confined to the SLN. The overall FNR was 12.6% which fell short of the study target of 10%, however if dual mapping with blue dye and radioisotope was used the FNR fell to 11%, and if 3 or more nodes were sampled the FNR was only 9% compared with 21% for 2 nodes and 31% if one node was removed. The SN FNAC study looked at SLNB in node positive patients, with immunohistochemistry (IHC) undertaken on all negative nodes; the FNR was 13%, which fell to 8% when nodes with ITCs were regarded as positive (109). A subset analysis of Z1071 utilizing IHC found a similar FNR of 9%.

The Europe-based SENTINA study had a more complex design including both cN0 and cN1 disease. Patients that were cN1 proceeded directly to post NACT SLNB, with an IR of 80% and a FNR of 14%. cN0 patients had a pre chemotherapy SLNB, and if positive had a second attempt at SLNB post NACT with ALND (110). The second line SLNB had an IR of 60% and a FNR of 52%, showing repeat SLNB has a poor success rate.

Within Z1071, a substudy of 170 patients examined the role of clipping the biopsied node and identifying the clip at the time of SLNB. The clip was present in a SLN in 76% of cases with a FNR of 7%, however in the remaining 24% where the clip was in a non-SLN the FNR was 19% (111). In 41% the clipped node was the only positive node. This has led to the evolution of targeted axillary sampling techniques, where the biopsied node is clipped or otherwise labelled and localised at the time of surgery and/ or at least 3 SLN are removed following dual localisation, achieving acceptably low FNR.

In a series of 12 patients, Caudle et al. clipped the positive biopsied node then placed a radioactive 125I seed before surgery to localise the clipped node; five underwent SLN, which included the clipped node in 4 patients (112). A total of 9 patients including the SLN group had an ALND; 4 had residual metastatic disease and the clipped node was positive in all cases. In a larger follow up series, removing the clipped node gave a FNR of 4%, which fell to 2% when combined with SLNB (113). In a similar approach, a Dutch group used 125I seed to label the positive node at the time of diagnosis, termed the MARI procedure (Marking the Axillary lymph node with Radioactive I) then removed the labelled node alone with a FNR of 7% (114).

The Mayo Clinic group reported 38 SLNB after clipping the biopsied node; 25 had a 125I seed placed in the clipped node, 9 had no preoperative localisation of the clip, and 4 had no documentation (115). In the 25 patients with the 125I seed, the labelled node was successfully identified preoperatively in 20; in the remaining 14 where the seed was not localised or localisation was not attempted, the clipped node was found in 11. Overall, the IR for the clip was 78% with a FNR of 3%. The same group had trialled using HydroMARK gel clips to mark the biopsied node but found these were no longer visible following NACT, however in the Spanish ILINA trial placement of Hydro-MARK clips with intraoperative US successfully localised the clipped node in 96% of cases, with a 4% FNR when combined with SLNB; in all cases the clipped node was positive except one false negative case where both clipped node and SLN were negative (116).

In a separate single institution series of 630 cN1 patients without clipping of the positive node, 91% converted to cN0 post NACT and proceeded to SLNB (117, 118). Three or more SLNs were mapped in 93% of cases, regarded as adequate mapping, with 7% having less than 3 nodes identified and complete failure in 2%. Unsuccessful mapping was associated with high body mass index and presence of LVI. In patients with successful mapping, 41% had nodal pCR and were able to avoid ALND, by molecular subtype 20% of HR+/HER2-, 44% of TNBC, 55% of HR+/HER2+ and 78% of HR-/ HER2+. Of note, 43% of patients with unsuccessful mapping also achieved an axillary pCR. Other predictors for avoiding ALND included ductal or apocrine histological subtype (44% and 50% versus 17% for lobular cancers), grade 3 cancers (54% versus 24% for grade 2 and 14% for grade 1) and absence of LVI (78% versus 22%). Grade 3, molecular subtype and presence of LVI remained significant predictors of ALND on multivariate analysis. This supports the conclusion from an earlier study that clipping the biopsied node is not required if there is thorough SLN technique with dual labelling and removal of 3 or more nodes at the time of SLNB (119).

The ISPY-2 trial group have published guidance on surgical management of the axilla for use in clinical trials that is generalizable to routine practice (3). For cN0 patients, SLN with removal of at least 2 nodes is advised. For proven node positive patients, the biopsied node should be marked at the time of diagnosis with SLN or ALND after completion of NACT. Where SLN is performed, dual tracer mapping of the SLN is required with identification and removal of the clipped node. If the node was not clipped, a minimum of 2 SLNs must be removed. If the SLN is positive ALND is advised but not mandated; however, if RCB calculation is part of the trial then completion ALND is needed to determine the RCB score. In multidisciplinary UK guidelines, in patients with a positive axilla SLN may be considered post NACT but dual mapping with removal of four nodes is advised (120). If any residual disease including ITCs is identified then ALND is recommended.

Of note, a recent review of the US NCD has shown an increase in adoption of SLNB for cN+ patients post NACT from 32% in 2012 to 49% in 2015, with SLNB more frequent in younger patients, TNBC or HER2+ disease, and following BCS (5). Of concern, follow up ALND was not performed for 37% of patients with ITCs (21% in 2012 increasing to 49% in 2015), 24% with micrometastases (19% in 2012 to 31% in 2015) and 13% with ypN1 macrometastases. This is despite clinical guidelines recommending ALND for any residual nodal disease including ITCs post NACT due to a lack of clinical evidence on safety of omission of ALND. Studies post NACT show higher FNR with additional non-SLN positivity in 17% of cases with ITCs, 64% with micrometastases and 62% with macrometastases (121). There is evidence showing worse DFS for ypN0(i+) and ypN1(mic) (1.9 and 2.2 times increased mortality respectively); this was true for both cN0 and cN1 disease, with the greatest impact of low volume residual nodal disease in TNBC and HER2+ cancers (89). Using NCD data, Almahariq et al. showed inferior survival outcomes in ypN1 patients that underwent SLNB alone with regional nodal irradiation, with 71% 5 year OS compared with 77% in those that had ALND (122). There is still limited data on LRR rates in patients who achieve axillary pCR post NACT. The study of Pitilin et al. found 17 LRR in 602 patients after 34 months of follow up, 3 in patients that were ypN0; of interest none of the 9 patients with ITCs had a LRR (123).

Results of two ongoing clinical trials are awaited. The NSABP B-51/RTOG 1304 trial is looking at the oncological safety of SLNB alone in node positive patients that revert to node negative post NACT, and is randomising patients to regional nodal irradiation versus no further axillary therapy. In contrast, the Alliance 11202 trial will examine the group of women with positive SLNB post NACT and randomise them to nodal radiotherapy versus ALND. Of note, both trials regard women with ITCs as node negative so will not provide direct evidence as to the need for further axillary therapy in this important subset of patients.

A rare clinical scenario is presentation with axillary nodal disease and no identifiable primary breast tumour. A recent study looking at 28 women with occult primary breast cancer found a pCR rate of 80%, 93% in those with cN1 disease, suggesting that SLN alone post NACT may be an option for these patients (124). Interestingly, looking at the molecular subtypes the pCR rate was 50% in ER+/HER2- tumours, 88% for TNBC and 100% for HER2+ disease, higher than for women with an identifiable breast primary in most series. One proposed theory is this represents a subset of tumours that invoke a strong immune response with regression of the primary disease, and immune therapies may be a future treatment option for these patients.

Conclusion

In conclusion, NACT is now routine breast cancer management. Assessment of response is becoming increasingly important in adjuvant therapy decisions, and more than ever the pathologist plays a vital role in patient care. Management of the axilla remains controversial but there is growing evidence supporting the safety of SLNB in previously node positive patients, however even minimal residual nodal involvement in the form of ITCs and micrometastases has adverse prognostic significance and clinical evidence for the safety of omitting ALND in these patients is currently lacking.

Conflict of Interest: The author declares that she has no conflict of interest.

Acknowledgement: This research was supported by the NIHR Cambridge Biomedical Research Centre (BRC-1215-20014). The views expressed are those of the authors and not necessarily those of the NIHR or the Department of Health and Social Care

References

- Cortazar P, Zhang L, Untch M, Mehta K, Costantino JP, Wolmark N, et al. Pathological complete response and long-term clinical benefit in breast cancer: the CTNeoBC pooled analysis. Lancet. 2014;384(9938):164-72.
- King TA, Morrow M. Surgical issues in patients with breast cancer receiving neoadjuvant chemotherapy. Nat Rev Clin Oncol. 2015;12(6):335-43.
- 3. Boughey JC, Alvarado MD, Lancaster RB, Fraser Symmans W, Mukhtar R, Wong JM, et al. Surgical Standards for Management of the Axilla in Breast Cancer Clinical Trials with Pathological Complete Response Endpoint. NPJ Breast Cancer. 2018;4:26.
- 4. Morrow M, Dang CT. Sentinel node biopsy after neoadjuvant chemotherapy: a new standard for patients with axillary metastases? JAMA. 2013;310(14):1449-50.
- Wong SM, Weiss A, Mittendorf EA, King TA, Golshan M. Surgical Management of the Axilla in Clinically Node-Positive Patients Receiving Neoadjuvant Chemotherapy: A National Cancer Database Analysis. Ann Surg Oncol. 2019;26(11):3517-25.
- 6. Pelizzari G, Gerratana L, Basile D, Fanotto V, Bartoletti M, Liguori A, et al. Post-neoadjuvant strategies in breast cancer: From risk assessment to treatment escalation. Cancer Treat Rev. 2019;72:7-14.
- von Minckwitz G, Untch M, Blohmer JU, Costa SD, Eidtmann H, Fasching PA, et al. Definition and impact of pathologic complete response on prognosis after neoadjuvant chemotherapy in various intrinsic breast cancer subtypes. J Clin Oncol. 2012;30(15):1796-804.
- 8. U.S. Food and Drug Administration. Guidance for Industry: Pathological Complete Response in Neoadjuvant Treatment of High-Risk Early-Stage Breast Cancer: Use as an Endpoint to Support Accelerated Approval. [cited 2020 Dec 26] Available from: http://www.fda.gov/downloads/ Drugs/GuidanceComplianceRegulatoryInformation/ Guidances/UCM305501.pdf2014. Add a date of citation in the red parentheses

- 9. Barker AD, Sigman CC, Kelloff GJ, Hylton NM, Berry DA, Esserman LJ. I-SPY 2: an adaptive breast cancer trial design in the setting of neoadjuvant chemotherapy. Clin Pharmacol Ther. 2009;86(1):97-100.
- Esserman LJ, Woodcock J. Accelerating identification and regulatory approval of investigational cancer drugs. JAMA. 2011;306(23):2608-9.
- 11. File D, Curigliano G, Carey LA. Escalating and De-escalating Therapy for Early-Stage HER2-Positive Breast Cancer. Am Soc Clin Oncol Educ Book. 2020;40:1-11.
- Masuda N, Lee SJ, Ohtani S, Im YH, Lee ES, Yokota I, et al. Adjuvant Capecitabine for Breast Cancer after Preoperative Chemotherapy. N Engl J Med. 2017;376(22):2147-59.
- von Minckwitz G, Huang CS, Mano MS, Loibl S, Mamounas EP, Untch M, et al. Trastuzumab Emtansine for Residual Invasive HER2-Positive Breast Cancer. N Engl J Med. 2019;380(7):617-28.
- Symmans WF, Wei C, Gould R, Yu X, Zhang Y, Liu M, et al. Long-Term Prognostic Risk After Neoadjuvant Chemotherapy Associated With Residual Cancer Burden and Breast Cancer Subtype. J Clin Oncol. 2017;35(10):1049-60.
- 15. Yau C, Van der Noordaa M, Wei J, Osdoit M, Reyal F, Hamy AS, et al. Residual cancer burden after neoadjuvant therapy and long-term survival outcomes in breast cancer: A multi-center pooled analysis. Cancer Res. 2020;80(4 Suppl):GS5-01. doi: 10.1158/1538-7445. SABCS19-GS5-01.
- 16. Carey LA, Metzger R, Dees EC, Collichio F, Sartor CI, Ollila DW, et al. American Joint Committee on Cancer tumor-node-metastasis stage after neoadjuvant chemotherapy and breast cancer outcome. J Natl Cancer Inst. 2005;97(15):1137-42.
- Kantor O, Bao J, Jaskowiak N, Yao K, Tseng J. The Prognostic Value of the AJCC 8th Edition Staging System for Patients Undergoing Neoadjuvant Chemotherapy for Breast Cancer. Ann Surg Oncol. 2020;27(2):352-8.
- Edge SB, Byrd DR, Compton CC, Fritz AG, Greene FL, Trotti I, editors. Cancer Staging Handbook From the AJCC Cancer Staging Manual. 7th ed. New York: Springer-Verlag; 2010.
- Hortobagyi GN, Connolly JL, D'Orsi CJ, Edge SB, Mittendorf EA, Rugo H, et al. Breast. AJCC Cancer Staging Manual. 8th ed. New York: Springer; 2017. p. 589-628.
- 20. Greene FL, Page DL, Fleming ID, Fritz AG, Balch CM, Haller DG, et al., editors. AJCC Cancer Staging Manual. 6th ed. New York: Springer; 2002.
- Boughey JC, Ballman KV, McCall LM, Mittendorf EA, Symmans WF, Julian TB, et al. Tumor Biology and Response to Chemotherapy Impact Breast Cancer-specific Survival in Node-positive Breast Cancer Patients Treated With Neoadjuvant Chemotherapy: Long-term Follow-up From ACOSOG Z1071 (Alliance). Ann Surg. 2017;266(4):667-76.

- 22. Hayashi N, Takahashi Y, Matsuda N, Tsunoda H, Yoshida A, Suzuki K, et al. The Prognostic Effect of Changes in Tumor Stage and Nodal Status After Neoadjuvant Chemotherapy in Each Primary Breast Cancer Subtype. Clin Breast Cancer. 2018;18(2):e219-29.
- 23. Hieken TJ, Murphy BL, Boughey JC, Degnim AC, Glazebrook KN, Hoskin TL. Influence of Biologic Subtype of Inflammatory Breast Cancer on Response to Neoadjuvant Therapy and Cancer Outcomes. Clin Breast Cancer. 2018;18(4):e501-6.
- Houssami N, Macaskill P, von Minckwitz G, Marinovich ML, Mamounas E. Meta-analysis of the association of breast cancer subtype and pathologic complete response to neoadjuvant chemotherapy. Eur J Cancer. 2012;48(18):3342-54.
- 25. Prat A, Fan C, Fernandez A, Hoadley KA, Martinello R, Vidal M, et al. Response and survival of breast cancer intrinsic subtypes following multi-agent neoadjuvant chemotherapy. BMC Med. 2015;13:303.
- 26. Foldi J, Mougalian S, Silber A, Lannin D, Killelea B, Chagpar A, et al. Single-arm, neoadjuvant, phase II trial of pertuzumab and trastuzumab administered concomitantly with weekly paclitaxel followed by 5-fluoruracil, epirubicin, and cyclophosphamide (FEC) for stage I-III HER2-positive breast cancer. Breast Cancer Res Treat. 2018;169(2):333-40.
- 27. Brandao M, Caparica R, Malorni L, Prat A, Carey LA, Piccart M. What Is the Real Impact of Estrogen Receptor Status on the Prognosis and Treatment of HER2-Positive Early Breast Cancer? Clin Cancer Res. 2020;26(12):2783-8.
- Prat A, Carey LA, Adamo B, Vidal M, Tabernero J, Cortes J, et al. Molecular features and survival outcomes of the intrinsic subtypes within HER2-positive breast cancer. J Natl Cancer Inst. 2014;106(8):dju152.
- 29. Prat A, Bianchini G, Thomas M, Belousov A, Cheang MC, Koehler A, et al. Research-based PAM50 subtype predictor identifies higher responses and improved survival outcomes in HER2-positive breast cancer in the NOAH study. Clin Cancer Res. 2014;20(2):511-21.
- 30. Schettini F, Pascual T, Conte B, Chic N, Braso-Maristany F, Galvan P, et al. HER2-enriched subtype and pathological complete response in HER2-positive breast cancer: A systematic review and meta-analysis. Cancer Treat Rev. 2020;84:101965.
- Pernas S, Tolaney SM. Targeting HER2 heterogeneity in early-stage breast cancer. Curr Opin Oncol. 2020;32(6):545-54.
- 32. Guiu S, Gauthier M, Coudert B, Bonnetain F, Favier L, Ladoire S, et al. Pathological complete response and survival according to the level of HER-2 amplification after trastuzumab-based neoadjuvant therapy for breast cancer. Br J Cancer. 2010;103(9):1335-42.
- 33. Wu Z, Xu S, Zhou L, Yin W, Lin Y, Du Y, et al. Clinical significance of quantitative HER2 gene amplification as

related to its predictive value in breast cancer patients in neoadjuvant setting. Onco Targets Ther. 2018;11:801-8.

- 34. Bianchini G, Kiermaier A, Bianchi GV, Im YH, Pienkowski T, Liu MC, et al. Biomarker analysis of the NeoSphere study: pertuzumab, trastuzumab, and docetaxel versus trastuzumab plus docetaxel, pertuzumab plus trastuzumab, or pertuzumab plus docetaxel for the neoadjuvant treatment of HER2-positive breast cancer. Breast Cancer Res. 2017;19(1):16.
- 35. Krystel-Whittemore M, Xu J, Brogi E, Ventura K, Patil S, Ross DS, et al. Pathologic complete response rate according to HER2 detection methods in HER2-positive breast cancer treated with neoadjuvant systemic therapy. Breast Cancer Res Treat. 2019;177(1):61-6.
- 36. Akashi M, Yamaguchi R, Kusano H, Ogasawara S, Abe E, Obara H, et al. Androgen receptor expression is useful to predict the therapeutic effect in HER2-positive breast carcinoma. Breast Cancer Res Treat. 2020;184(2):277-85.
- 37. Sharma P, Connolly RM, Roussos Torres ET, Thompson A. Best Foot Forward: Neoadjuvant Systemic Therapy as Standard of Care in Triple-Negative and HER2-Positive Breast Cancer. Am Soc Clin Oncol Educ Book. 2020;40:1-16.
- Lehmann BD, Jovanovic B, Chen X, Estrada MV, Johnson KN, Shyr Y, et al. Refinement of Triple-Negative Breast Cancer Molecular Subtypes: Implications for Neoadjuvant Chemotherapy Selection. PLoS One. 2016;11(6):e0157368.
- 39. Masuda H, Baggerly KA, Wang Y, Zhang Y, Gonzalez-Angulo AM, Meric-Bernstam F, et al. Differential response to neoadjuvant chemotherapy among 7 triple-negative breast cancer molecular subtypes. Clin Cancer Res. 2013;19(19):5533-40.
- 40. Lehmann BD, Pietenpol JA, Tan AR. Triple-negative breast cancer: molecular subtypes and new targets for therapy. Am Soc Clin Oncol Educ Book. 2015:e31-9.
- 41. Gao G, Wang Z, Qu X, Zhang Z. Prognostic value of tumor-infiltrating lymphocytes in patients with triple-negative breast cancer: a systematic review and meta-analysis. BMC Cancer. 2020;20(1):179.
- 42. Gonzalez-Martinez S, Perez-Mies B, Carretero-Barrio I, Palacios-Berraquero ML, Perez-Garcia J, Cortes J, et al. Molecular Features of Metaplastic Breast Carcinoma: An Infrequent Subtype of Triple Negative Breast Carcinoma. Cancers (Basel). 2020;12(7):1832.
- 43. Reddy TP, Rosato RR, Li X, Moulder S, Piwnica-Worms H, Chang JC. A comprehensive overview of metaplastic breast cancer: clinical features and molecular aberrations. Breast Cancer Res. 2020;22(1):121.
- 44. Al-Hilli Z, Choong G, Keeney MG, Visscher DW, Ingle JN, Goetz MP, et al. Metaplastic breast cancer has a poor response to neoadjuvant systemic therapy. Breast Cancer Res Treat. 2019;176(3):709-16.
- 45. Han M, Salamat A, Zhu L, Zhang H, Clark BZ, Dabbs DJ, et al. Metaplastic breast carcinoma: a clinical-pathologic

study of 97 cases with subset analysis of response to neoadjuvant chemotherapy. Mod Pathol. 2019;32(6):807-16.

- Pareja F, Weigelt B, Reis-Filho JS. Problematic breast tumors reassessed in light of novel molecular data. Mod Pathol. Epub 2020 Oct 6.
- Cheang MC, Martin M, Nielsen TO, Prat A, Voduc D, Rodriguez-Lescure A, et al. Defining breast cancer intrinsic subtypes by quantitative receptor expression. Oncologist. 2015;20(5):474-82.
- 48. Sorlie T, Perou CM, Tibshirani R, Aas T, Geisler S, Johnsen H, et al. Gene expression patterns of breast carcinomas distinguish tumor subclasses with clinical implications. Proc Natl Acad Sci U S A. 2001;98(19):10869-74.
- Sparano JA, Gray RJ, Makower DF, Pritchard KI, Albain KS, Hayes DF, et al. Prospective Validation of a 21-Gene Expression Assay in Breast Cancer. N Engl J Med. 2015;373(21):2005-14.
- 50. Esserman LJ, Berry DA, Cheang MC, Yau C, Perou CM, Carey L, et al. Chemotherapy response and recurrencefree survival in neoadjuvant breast cancer depends on biomarker profiles: results from the I-SPY 1 TRIAL (CALGB 150007/150012; ACRIN 6657). Breast Cancer Res Treat. 2012;132(3):1049-62.
- 51. Ohnstad HO, Borgen E, Falk RS, Lien TG, Aaserud M, Sveli MAT, et al. Prognostic value of PAM50 and risk of recurrence score in patients with early-stage breast cancer with long-term follow-up. Breast Cancer Res. 2017;19(1):120.
- Ribnikar D, Cardoso F. Tailoring Chemotherapy in Early-Stage Breast Cancer: Based on Tumor Biology or Tumor Burden? Am Soc Clin Oncol Educ Book. 2016;35:e31-8.
- 53. Boughey JC, Wagner J, Garrett BJ, Harker L, Middleton LP, Babiera GV, et al. Neoadjuvant chemotherapy in invasive lobular carcinoma may not improve rates of breast conservation. Ann Surg Oncol. 2009;16(6):1606-11.
- 54. Guiu S, Wolfer A, Jacot W, Fumoleau P, Romieu G, Bonnetain F, et al. Invasive lobular breast cancer and its variants: how special are they for systemic therapy decisions? Crit Rev Oncol Hematol. 2014;92(3):235-57.
- 55. Petruolo OA, Pilewskie M, Patil S, Barrio AV, Stempel M, Wen HY, et al. Standard Pathologic Features Can Be Used to Identify a Subset of Estrogen Receptor-Positive, HER2 Negative Patients Likely to Benefit from Neoadjuvant Chemotherapy. Ann Surg Oncol. 2017;24(9):2556-62.
- 56. Truin W, Vugts G, Roumen RM, Maaskant-Braat AJ, Nieuwenhuijzen GA, van der Heiden-van der Loo M, et al. Differences in Response and Surgical Management with Neoadjuvant Chemotherapy in Invasive Lobular Versus Ductal Breast Cancer. Ann Surg Oncol. 2016;23(1):51-7.
- Delpech Y, Coutant C, Hsu L, Barranger E, Iwamoto T, Barcenas CH, et al. Clinical benefit from neoadjuvant chemotherapy in oestrogen receptor-positive invasive ductal and lobular carcinomas. Br J Cancer. 2013;108(2):285-91.

- 58. Balmativola D, Marchio C, Maule M, Chiusa L, Annaratone L, Maletta F, et al. Pathological non-response to chemotherapy in a neoadjuvant setting of breast cancer: an inter-institutional study. Breast Cancer Res Treat. 2014;148(3):511-23.
- 59. Denkert C, Loibl S, Muller BM, Eidtmann H, Schmitt WD, Eiermann W, et al. Ki67 levels as predictive and prognostic parameters in pretherapeutic breast cancer core biopsies: a translational investigation in the neoadjuvant GeparTrio trial. Ann Oncol. 2013;24(11):2786-93.
- 60. Jones RL, Salter J, A'Hern R, Nerurkar A, Parton M, Reis-Filho JS, et al. The prognostic significance of Ki67 before and after neoadjuvant chemotherapy in breast cancer. Breast Cancer Res Treat. 2009;116(1):53-68.
- 61. von Minckwitz G, Schmitt WD, Loibl S, Muller BM, Blohmer JU, Sinn BV, et al. Ki67 measured after neoadjuvant chemotherapy for primary breast cancer. Clin Cancer Res. 2013;19(16):4521-31.
- 62. Allison KH, Hammond MEH, Dowsett M, McKernin SE, Carey LA, Fitzgibbons PL, et al. Estrogen and Progesterone Receptor Testing in Breast Cancer: ASCO/CAP Guideline Update. J Clin Oncol. 2020;38(12):1346-66.
- Deyarmin B, Kane JL, Valente AL, van Laar R, Gallagher C, Shriver CD, et al. Effect of ASCO/CAP guidelines for determining ER status on molecular subtype. Ann Surg Oncol. 2013;20(1):87-93.
- 64. Iwamoto T, Booser D, Valero V, Murray JL, Koenig K, Esteva FJ, et al. Estrogen receptor (ER) mRNA and ERrelated gene expression in breast cancers that are 1% to 10% ER-positive by immunohistochemistry. J Clin Oncol. 2012;30(7):729-34.
- 65. Whitworth P, Beitsch P, Mislowsky A, Pellicane JV, Nash C, Murray M, et al. Chemosensitivity and Endocrine Sensitivity in Clinical Luminal Breast Cancer Patients in the Prospective Neoadjuvant Breast Registry Symphony Trial (NBRST) Predicted by Molecular Subtyping. Ann Surg Oncol. 2017;24(3):669-75.
- 66. Bossuyt V, Provenzano E, Symmans WF, Boughey JC, Coles C, Curigliano G, et al. Recommendations for standardized pathological characterization of residual disease for neoadjuvant clinical trials of breast cancer by the BIG-NABCG collaboration. Ann Oncol. 2015;26(7):1280-91.
- 67. Bossuyt V, Spring L. Pathologic evaluation of response to neoadjuvant therapy drives treatment changes and improves long-term outcomes for breast cancer patients. Breast J. 2020;26(6):1189-98.
- Carmon M, Zilber S, Gekhtman D, Olsha O, Hadar T, Golomb E. Hygroscopic sonographically detectable clips form characteristic breast and lymph node pseudocysts. Mod Pathol. 2018;31(1):62-7.
- 69. Weiss A, Lee KC, Romero Y, Ward E, Kim Y, Ojeda-Fournier H, et al. Calcifications on mammogram do not correlate with tumor size after neoadjuvant chemotherapy. Ann Surg Oncol. 2014;21(10):3310-6.

- 70. Provenzano E, Bossuyt V, Viale G, Cameron D, Badve S, Denkert C, et al. Standardization of pathologic evaluation and reporting of postneoadjuvant specimens in clinical trials of breast cancer: recommendations from an international working group. Mod Pathol. 2015;28(9):1185-201.
- Symmans WF, Peintinger F, Hatzis C, Rajan R, Kuerer H, Valero V, et al. Measurement of residual breast cancer burden to predict survival after neoadjuvant chemotherapy. J Clin Oncol. 2007;25(28):4414-22.
- 72. Hennessy BT, Hortobagyi GN, Rouzier R, Kuerer H, Sneige N, Buzdar AU, et al. Outcome after pathologic complete eradication of cytologically proven breast cancer axillary node metastases following primary chemotherapy. J Clin Oncol. 2005;23(36):9304-11.
- 73. Cure H, Amat S, Penault-Llorca F, le Bouedec G, Ferriere JP, Mouret-Reynier MA, et al. Prognostic value of residual node involvement in operable breast cancer after induction chemotherapy. Breast Cancer Res Treat. 2002;76(1):37-45.
- 74. Klauber-DeMore N, Ollila DW, Moore DT, Livasy C, Calvo BF, Kim HJ, et al. Size of residual lymph node metastasis after neoadjuvant chemotherapy in locally advanced breast cancer patients is prognostic. Ann Surg Oncol. 2006;13(5):685-91.
- 75. von Minckwitz G, Darb-Esfahani S, Loibl S, Huober J, Tesch H, Solbach C, et al. Responsiveness of adjacent ductal carcinoma in situ and changes in HER2 status after neoadjuvant chemotherapy/trastuzumab treatment in early breast cancer-results from the GeparQuattro study (GBG 40). Breast Cancer Res Treat. 2012;132(3):863-70.
- 76. Cheng E, Ko D, Nguyen M, Moo TA, Andreopoulou E, Hoda SA, et al. Residual Pure Intralymphatic Breast Carcinoma Following Neoadjuvant Chemotherapy Is Indicative of Poor Clinical Outcome, Even in Node-Negative Patients. Am J Surg Pathol. 2017;41(9):1275-82.
- Rabban JT, Glidden D, Kwan ML, Chen YY. Pure and predominantly pure intralymphatic breast carcinoma after neoadjuvant chemotherapy: an unusual and adverse pattern of residual disease. Am J Surg Pathol. 2009;33(2):256-63.
- 78. Guilbert MC, Overmoyer B, Lester SC. Pure Intralymphatic Invasion in the Absence of Stromal Invasion After Neoadjuvant Therapy: A Rare Pattern of Residual Breast Carcinoma. Am J Surg Pathol. 2018;42(5):679-86.
- 79. Abdel-Fatah TM, Ball G, Lee AH, Pinder S, MacMilan RD, Cornford E, et al. Nottingham Clinico-Pathological Response Index (NPRI) after neoadjuvant chemotherapy (Neo-ACT) accurately predicts clinical outcome in locally advanced breast cancer. Clin Cancer Res. 2015;21(5):1052-62.
- Yi M, Lin H, Bedrosian I, Shen Y, Hunt KK, Chavez-Mac-Gregor M, et al. Staging for Breast Cancer Patients Receiving Neoadjuvant Chemotherapy: Utility of Incorporating Biologic Factors. Ann Surg Oncol. 2020;27(2):359-66.
- 81. Murata Y, Kubota K, Hamada N, Miyatake K, Tadokoro M, Nakatani K, et al. Diffusion-weighted magnetic reso-

nance imaging for assessment after neoadjuvant chemotherapy in breast cancer, based on morphological concepts. Oncol Lett. 2010;1(2):293-8.

- 82. Ballesio L, Gigli S, Di Pastena F, Giraldi G, Manganaro L, Anastasi E, et al. Magnetic resonance imaging tumor regression shrinkage patterns after neoadjuvant chemotherapy in patients with locally advanced breast cancer: Correlation with tumor biological subtypes and pathological response after therapy. Tumour Biol. 2017;39(3):1010428317694540.
- 83. Pastorello RG, Laws A, Grossmith S, King C, McGrath M, Mittendorf EA, et al. Clinico-pathologic predictors of patterns of residual disease following neoadjuvant chemotherapy for breast cancer. Mod Pathol. 2020. doi: 10.1038/ s41379-020-00714-5. Online ahead of print.
- 84. Akay CL, Meric-Bernstam F, Hunt KK, Grubbs EG, Bedrosian I, Tucker SL, et al. Evaluation of the MD Anderson Prognostic Index for local-regional recurrence after breast conserving therapy in patients receiving neoadjuvant chemotherapy. Ann Surg Oncol. 2012;19(3):901-7.
- 85. Choi J, Laws A, Hu J, Barry W, Golshan M, King T. Margins in Breast-Conserving Surgery After Neoadjuvant Therapy. Ann Surg Oncol. 2018;25(12):3541-7.
- 86. Apple SK, Suthar F. How do we measure a residual tumor size in histopathology (the gold standard) after neoadjuvant chemotherapy? Breast. 2006;15(3):370-6.
- 87. Ellis IO, Carder P, Hales S, Lee AH, Pinder S, Rakha EA, et al. Pathology reporting of breast disease in surgical excision specimens incorporating the dataset for histological reporting of breast cancer. London: The Royal College of Pathologists; 2016.
- 88. Guide for Measuring Cancer Cellularity, Examples of Gross & Microscopic Evaluation, Pathology Protocol for Macroscopic and Microscopic Assessment of RCB [cited 2020 Dec 26] Available from: http://www3.mdanderson. org/app/medcalc/index.cfm?pagename=jsconvert3
- 89. Wong SM, Almana N, Choi J, Hu J, Gagnon H, Natsuhara K, et al. Prognostic Significance of Residual Axillary Nodal Micrometastases and Isolated Tumor Cells After Neoadjuvant Chemotherapy for Breast Cancer. Ann Surg Oncol. 2019;26(11):3502-9.
- 90. Dieras V, Fumoleau P, Romieu G, Tubiana-Hulin M, Namer M, Mauriac L, et al. Randomized parallel study of doxorubicin plus paclitaxel and doxorubicin plus cyclophosphamide as neoadjuvant treatment of patients with breast cancer. J Clin Oncol. 2004;22(24):4958-65.
- Thomas JSJ, Provenzano E, Hiller L, Dunn J, Blenkinsop C, Grybowicz L, et al. Central pathology review with twostage quality assurance for pathological response after neoadjuvant chemotherapy in the ARTemis Trial. Mod Pathol. 2017;30(8):1069-77.
- 92. Provenzano E, Vallier AL, Champ R, Walland K, Bowden S, Grier A, et al. A central review of histopathology reports after breast cancer neoadjuvant chemotherapy in the neo-tango trial. Br J Cancer. 2013;108(4):866-72.

- 93. Chevallier B, Roche H, Olivier JP, Chollet P, Hurteloup P. Inflammatory breast cancer. Pilot study of intensive induction chemotherapy (FEC-HD) results in a high histologic response rate. Am J Clin Oncol. 1993;16(3):223-8.
- 94. Ogston KN, Miller ID, Payne S, Hutcheon AW, Sarkar TK, Smith I, et al. A new histological grading system to assess response of breast cancers to primary chemo-therapy: prognostic significance and survival. Breast. 2003;12(5):320-7.
- 95. Pinder SE, Provenzano E, Earl H, Ellis IO. Laboratory handling and histology reporting of breast specimens from patients who have received neoadjuvant chemo-therapy. Histopathology. 2007;50(4):409-17.
- Sataloff DM, Mason BA, Prestipino AJ, Seinige UL, Lieber CP, Baloch Z. Pathologic response to induction chemotherapy in locally advanced carcinoma of the breast: a determinant of outcome. J Am Coll Surg. 1995;180(3):297-306.
- 97. Mittendorf EA, Jeruss JS, Tucker SL, Kolli A, Newman LA, Gonzalez-Angulo AM, et al. Validation of a novel staging system for disease-specific survival in patients with breast cancer treated with neoadjuvant chemotherapy. J Clin Oncol. 2011;29(15):1956-62.
- Mittendorf EA, Vila J, Tucker SL, Chavez-MacGregor M, Smith BD, Symmans WF, et al. The Neo-Bioscore Update for Staging Breast Cancer Treated With Neoadjuvant Chemotherapy: Incorporation of Prognostic Biologic Factors Into Staging After Treatment. JAMA Oncol. 2016;2(7):929-36.
- Mrkonjic M, Berman HK, Done SJ, Youngson B, Mulligan AM. Breast specimen handling and reporting in the post-neoadjuvant setting: challenges and advances. J Clin Pathol. 2019;72(2):120-32.
- 100. Penault-Llorca F, Radosevic-Robin N. Biomarkers of residual disease after neoadjuvant therapy for breast cancer. Nat Rev Clin Oncol. 2016;13(8):487-503.
- 101. Provenzano E, Brown JP, Pinder SE. Pathological controversies in breast cancer: classification of ductal carcinoma in situ, sentinel lymph nodes and low volume metastatic disease and reporting of neoadjuvant chemotherapy specimens. Clin Oncol (R Coll Radiol). 2013;25(2):80-92.
- 102. Peintinger F, Sinn B, Hatzis C, Albarracin C, Downs-Kelly E, Morkowski J, et al. Reproducibility of residual cancer burden for prognostic assessment of breast cancer after neoadjuvant chemotherapy. Mod Pathol. 2015;28(7):913-20.
- 103. Naidoo K, Parham DM, Pinder SE. An audit of residual cancer burden reproducibility in a UK context. Histopathology. 2017;70(2):217-22.
- 104. Campbell JI, Yau C, Krass P, Moore D, Carey LA, Au A, et al. Comparison of residual cancer burden, American Joint Committee on Cancer staging and pathologic complete response in breast cancer after neoadjuvant chemotherapy: results from the I-SPY 1 TRIAL (CALGB

150007/150012; ACRIN 6657). Breast Cancer Res Treat. 2017;165(1):181-91.

- 105. Hunt KK, Yi M, Mittendorf EA, Guerrero C, Babiera GV, Bedrosian I, et al. Sentinel lymph node surgery after neoadjuvant chemotherapy is accurate and reduces the need for axillary dissection in breast cancer patients. Ann Surg. 2009;250(4):558-66.
- 106. Straver ME, Rutgers EJ, Russell NS, Oldenburg HS, Rodenhuis S, Wesseling J, et al. Towards rational axillary treatment in relation to neoadjuvant therapy in breast cancer. Eur J Cancer. 2009;45(13):2284-92.
- 107. Mamounas EP, Brown A, Anderson S, Smith R, Julian T, Miller B, et al. Sentinel node biopsy after neoadjuvant chemotherapy in breast cancer: results from National Surgical Adjuvant Breast and Bowel Project Protocol B-27. J Clin Oncol. 2005;23(12):2694-702.
- 108. Boughey JC, Suman VJ, Mittendorf EA, Ahrendt GM, Wilke LG, Taback B, et al. Sentinel lymph node surgery after neoadjuvant chemotherapy in patients with nodepositive breast cancer: the ACOSOG Z1071 (Alliance) clinical trial. JAMA. 2013;310(14):1455-61.
- 109. Boileau JF, Poirier B, Basik M, Holloway CM, Gaboury L, Sideris L, et al. Sentinel node biopsy after neoadjuvant chemotherapy in biopsy-proven node-positive breast cancer: the SN FNAC study. J Clin Oncol. 2015;33(3):258-64.
- 110. Kuehn T, Bauerfeind I, Fehm T, Fleige B, Hausschild M, Helms G, et al. Sentinel-lymph-node biopsy in patients with breast cancer before and after neoadjuvant chemotherapy (SENTINA): a prospective, multicentre cohort study. Lancet Oncol. 2013;14(7):609-18.
- 111. Boughey JC, Ballman KV, Le-Petross HT, McCall LM, Mittendorf EA, Ahrendt GM, et al. Identification and Resection of Clipped Node Decreases the False-negative Rate of Sentinel Lymph Node Surgery in Patients Presenting With Node-positive Breast Cancer (T0-T4, N1-N2) Who Receive Neoadjuvant Chemotherapy: Results From ACOSOG Z1071 (Alliance). Ann Surg. 2016;263(4):802-7.
- 112. Caudle AS, Yang WT, Mittendorf EA, Black DM, Hwang R, Hobbs B, et al. Selective surgical localization of axillary lymph nodes containing metastases in patients with breast cancer: a prospective feasibility trial. JAMA Surg. 2015;150(2):137-43.
- 113. Caudle AS, Yang WT, Krishnamurthy S, Mittendorf EA, Black DM, Gilcrease MZ, et al. Improved Axillary Evaluation Following Neoadjuvant Therapy for Patients With Node-Positive Breast Cancer Using Selective Evaluation of Clipped Nodes: Implementation of Targeted Axillary Dissection. J Clin Oncol. 2016;34(10):1072-8.
- 114. Donker M, Straver ME, Wesseling J, Loo CE, Schot M, Drukker CA, et al. Marking axillary lymph nodes with radioactive iodine seeds for axillary staging after neoadjuvant systemic treatment in breast cancer patients: the MARI procedure. Ann Surg. 2015;261(2):378-82.
- 115. Nguyen TT, Hieken TJ, Glazebrook KN, Boughey JC. Localizing the Clipped Node in Patients with Node-Positive

Breast Cancer Treated with Neoadjuvant Chemotherapy: Early Learning Experience and Challenges. Ann Surg Oncol. 2017;24(10):3011-6.

- 116. Siso C, de Torres J, Esgueva-Colmenarejo A, Espinosa-Bravo M, Rus N, Cordoba O, et al. Intraoperative Ultrasound-Guided Excision of Axillary Clip in Patients with Node-Positive Breast Cancer Treated with Neoadjuvant Therapy (ILINA Trial) : A New Tool to Guide the Excision of the Clipped Node After Neoadjuvant Treatment. Ann Surg Oncol. 2018;25(3):784-91.
- 117. Montagna G, Mamtani A, Knezevic A, Brogi E, Barrio AV, Morrow M. Selecting Node-Positive Patients for Axillary Downstaging with Neoadjuvant Chemotherapy. Ann Surg Oncol. 2020;27(11):4515-22.
- 118. Montagna G, Morrow M. ASO Author Reflections: Axillary Staging in Node-Positive Breast Cancer Patients Treated with Neoadjuvant Chemotherapy-Beyond Clinical Trials. Ann Surg Oncol. 2020;27(11):4523-4.
- 119. Barrio AV, Mamtani A, Edelweiss M, Eaton A, Stempel M, Murray MP, et al. How Often Is Treatment Effect Identified in Axillary Nodes with a Pathologic Complete Response After Neoadjuvant Chemotherapy? Ann Surg Oncol. 2016;23(11):3475-80.
- 120. Gandhi A, Coles C, Makris A, Provenzano E, Goyal A, Maxwell AJ, et al. Axillary Surgery Following Neoadju-

vant Chemotherapy - Multidisciplinary Guidance From the Association of Breast Surgery, Faculty of Clinical Oncology of the Royal College of Radiologists, UK Breast Cancer Group, National Coordinating Committee for Breast Pathology and British Society of Breast Radiology. Clin Oncol (R Coll Radiol). 2019;31(9):664-8.

- 121. Moo TA, Edelweiss M, Hajiyeva S, Stempel M, Raiss M, Zabor EC, et al. Is Low-Volume Disease in the Sentinel Node After Neoadjuvant Chemotherapy an Indication for Axillary Dissection? Ann Surg Oncol. 2018;25(6):1488-94.
- 122. Almahariq MF, Levitin R, Quinn TJ, Chen PY, Dekhne N, Kiran S, et al. Omission of Axillary Lymph Node Dissection is Associated with Inferior Survival in Breast Cancer Patients with Residual N1 Nodal Disease Following Neoadjuvant Chemotherapy. Ann Surg Oncol. Epub 2020 Jul 25.
- 123. Piltin MA, Hoskin TL, Day CN, Davis J Jr, Boughey JC. Oncologic Outcomes of Sentinel Lymph Node Surgery After Neoadjuvant Chemotherapy for Node-Positive Breast Cancer. Ann Surg Oncol. 2020;27(12):4795-801.
- 124. Botty Van den Bruele A, Lavery J, Plitas G, Pilewskie ML. Axillary Downstaging in Occult Primary Breast Cancer After Neoadjuvant Chemotherapy. Ann Surg Oncol. Epub 2020 Aug 19.